The Language of Anatomy
A. Directional Terms:



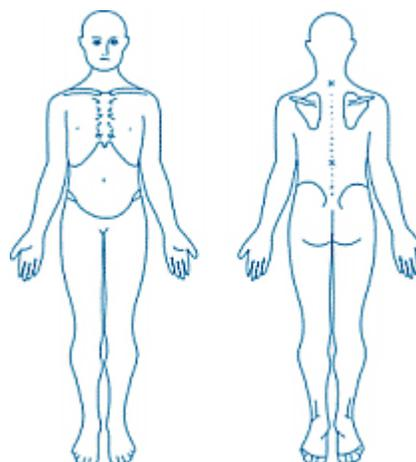

SUPERIOR		Forehead is superior to the _____
INFERIOR		Naval is inferior to the _____
ANTERIOR (*_____)		The sternum is anterior to the _____
POSTERIOR (*_____)		The heart is posterior to the _____
MEDIAL		The heart is medial to the _____
LATERAL		The arms are lateral to the _____
PROXIMAL		The elbow is proximal to the _____
DISTAL		The elbow is distal to the _____
SUPERFICIAL		The skin is superficial to the _____
DEEP		The lungs are deep to the _____

*** Ventral & Anterior and Dorsal & Posterior are the same in HUMANS**

